



Pierre FAJADET

H, 49 ans

Cl: RAS

ATCD: RAS

Bilan médical systématique

4
07/03/1963
05/09/2012
16:25:37
IMA 1

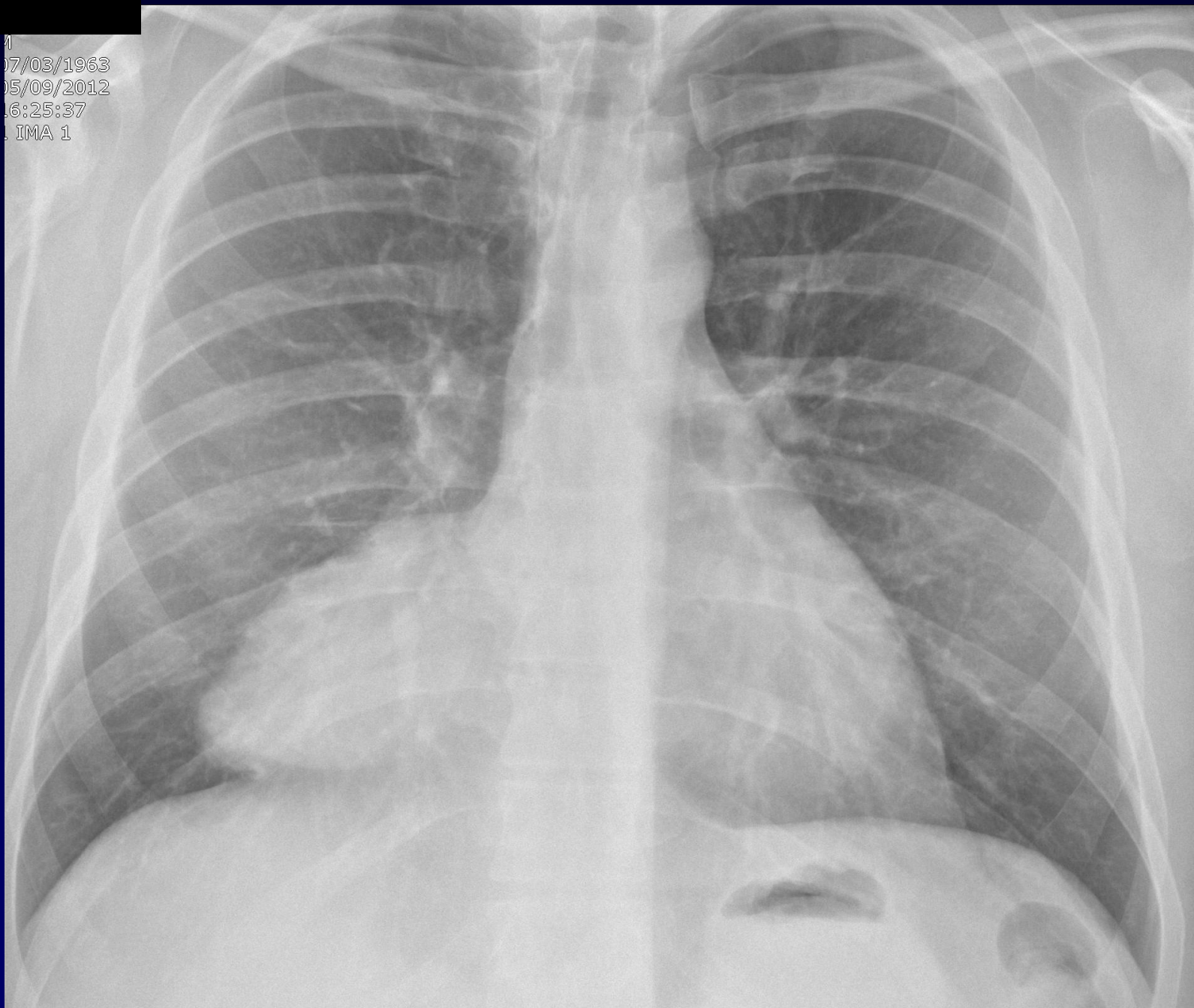

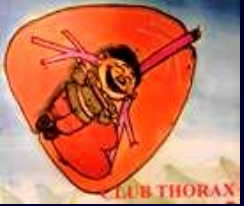

/2012
:05
1

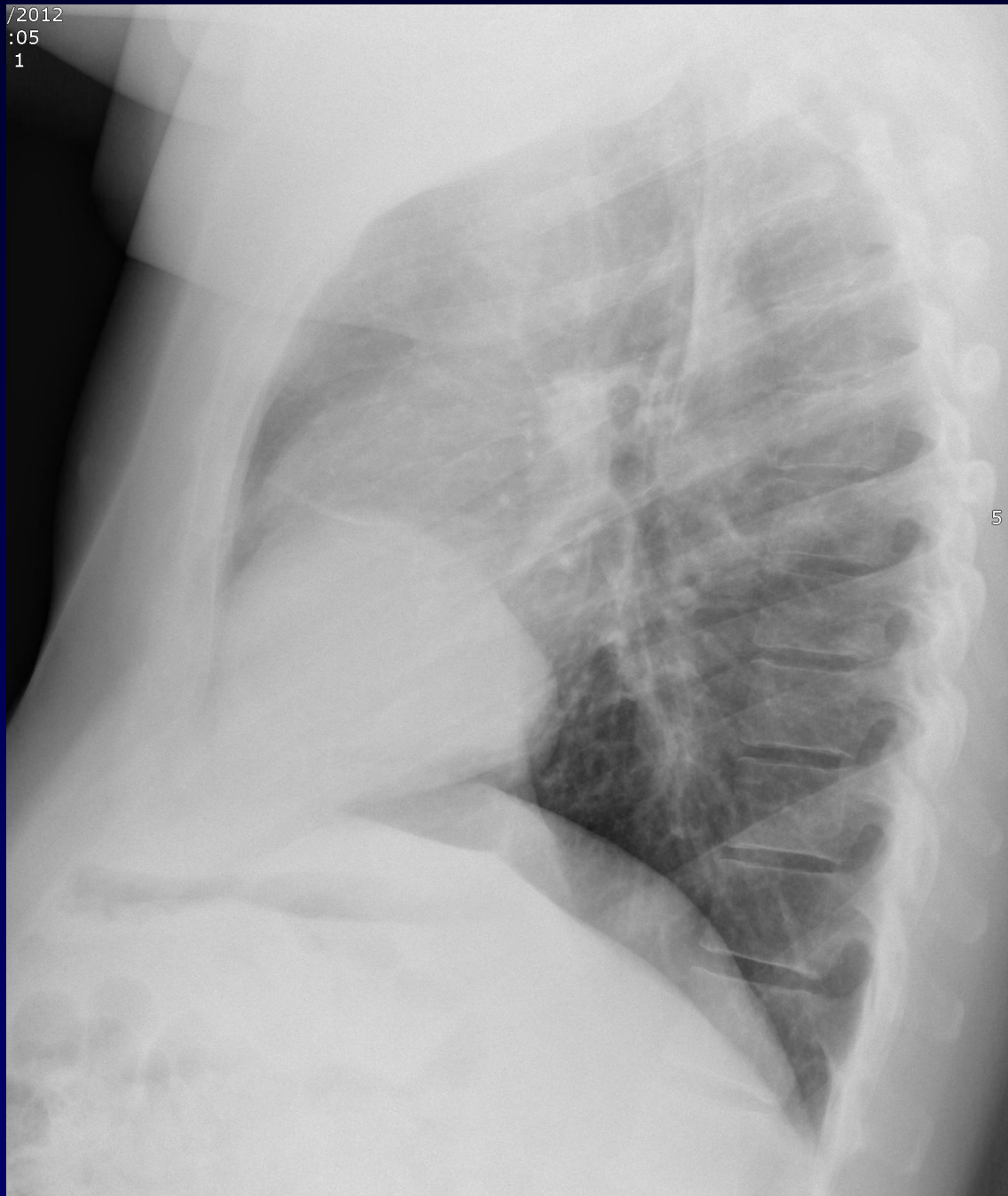

5 c





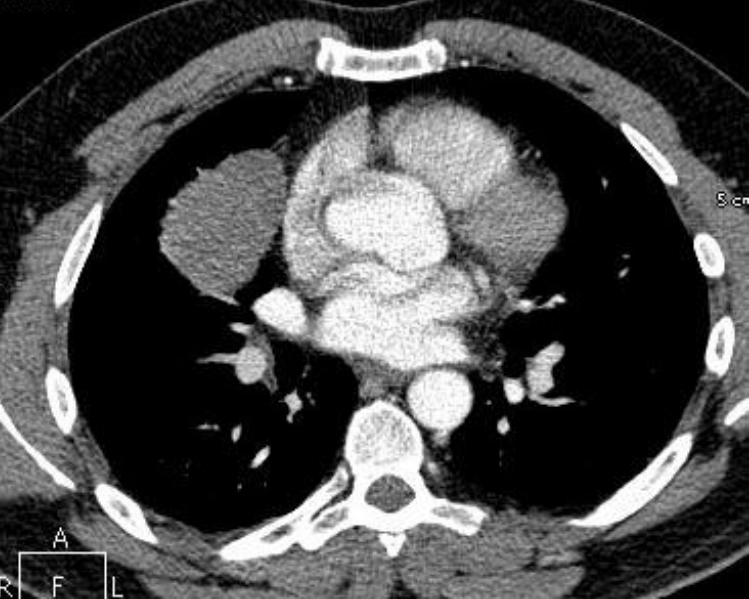

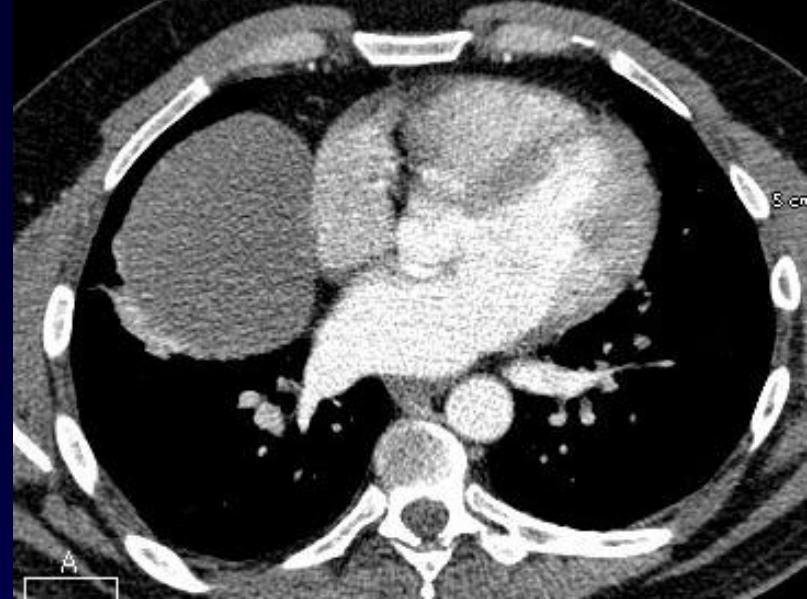

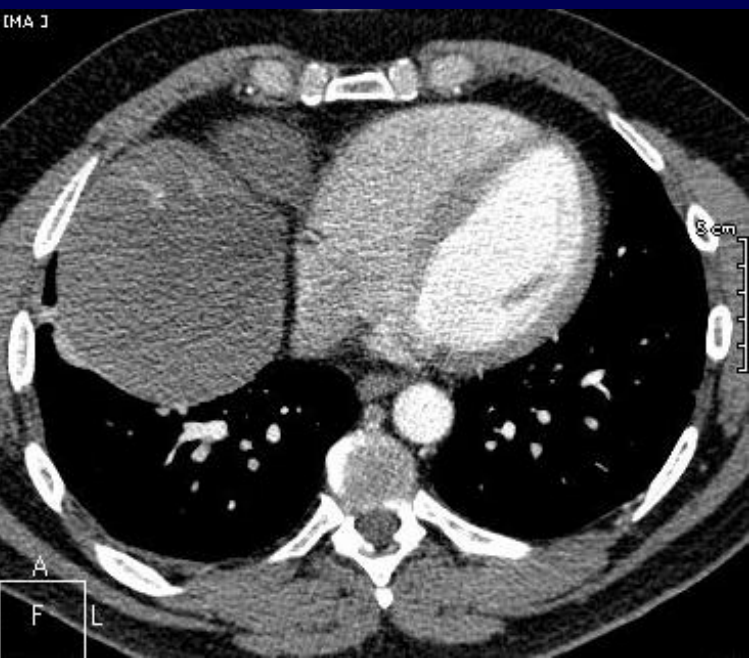

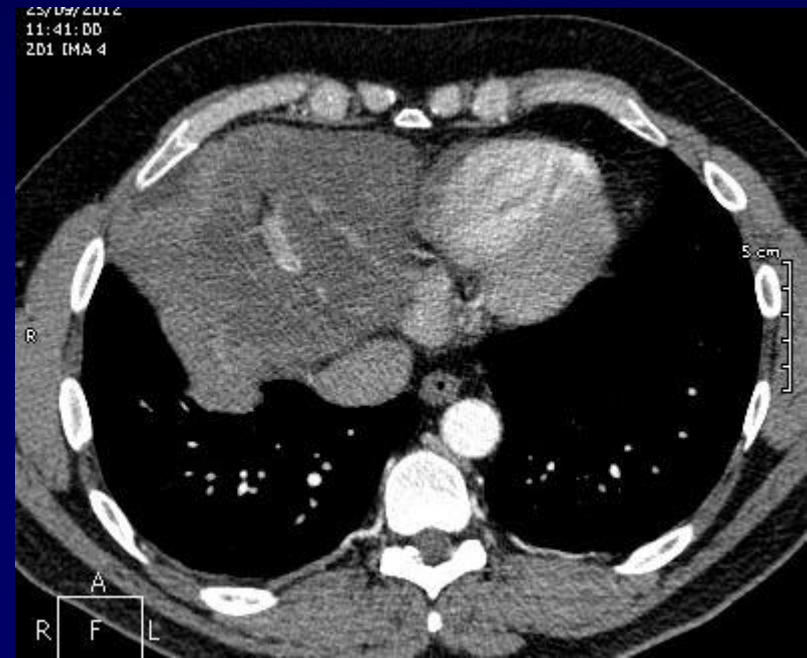

07/01/1963
25/09/2012
11:41:00
2D1 IMA 12







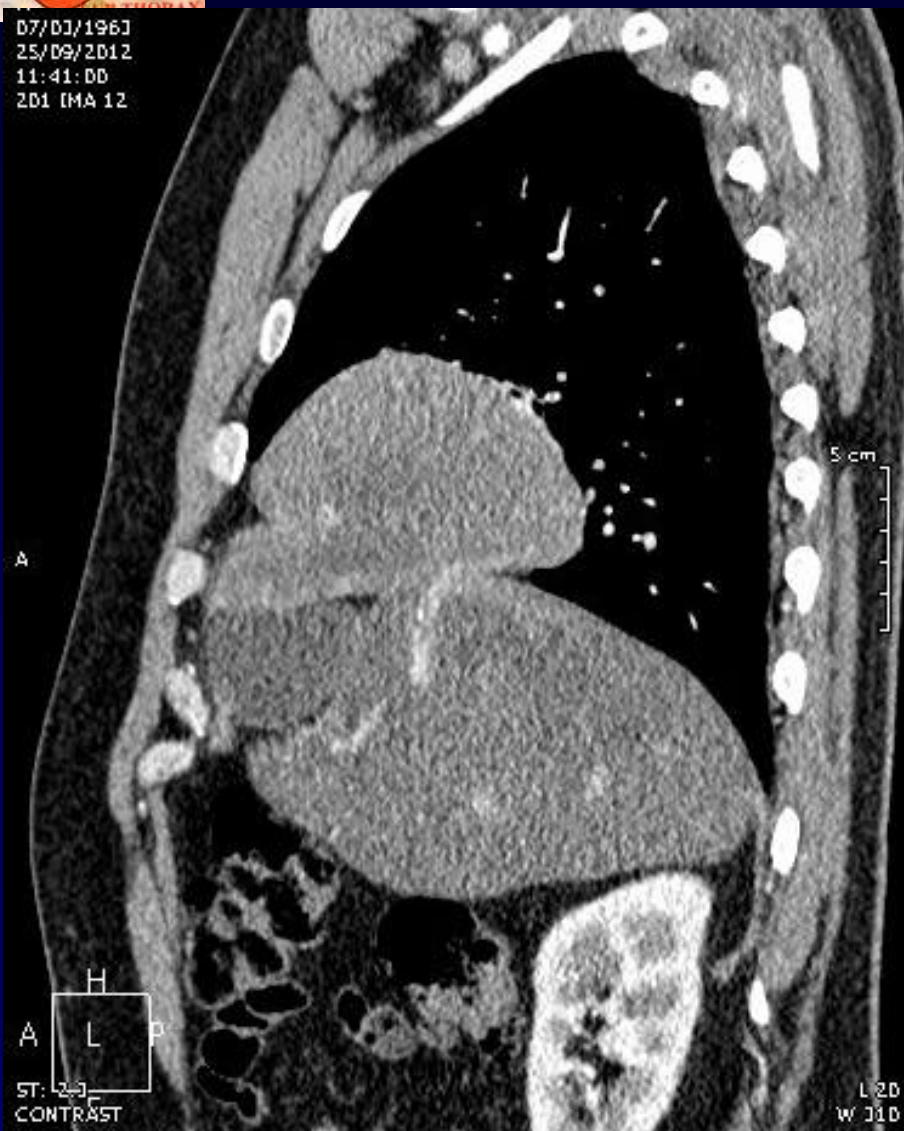

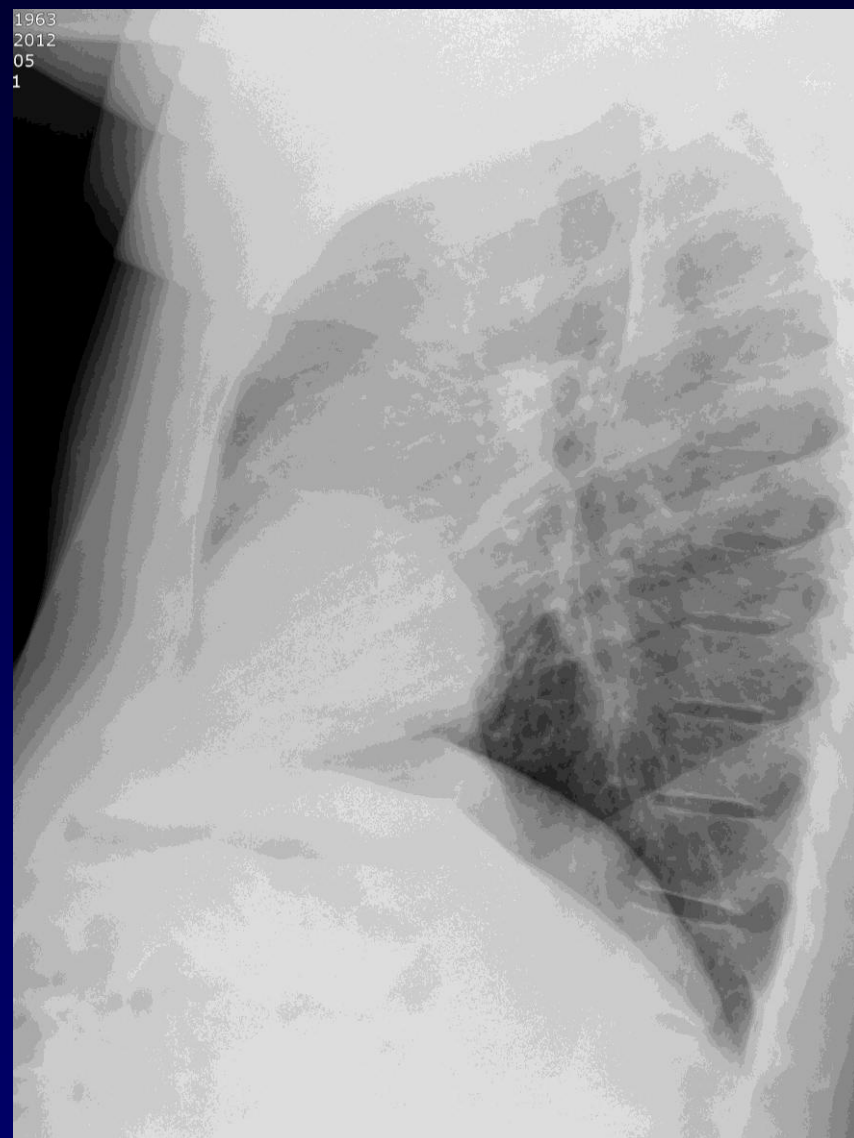

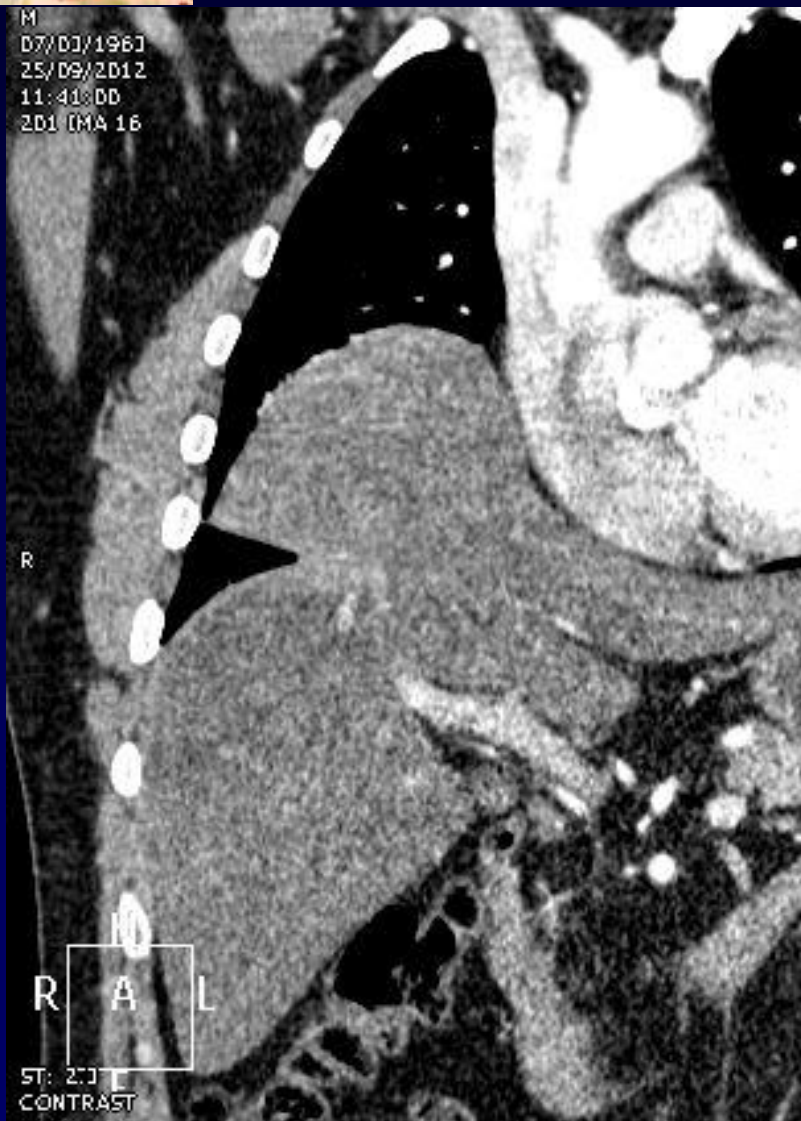

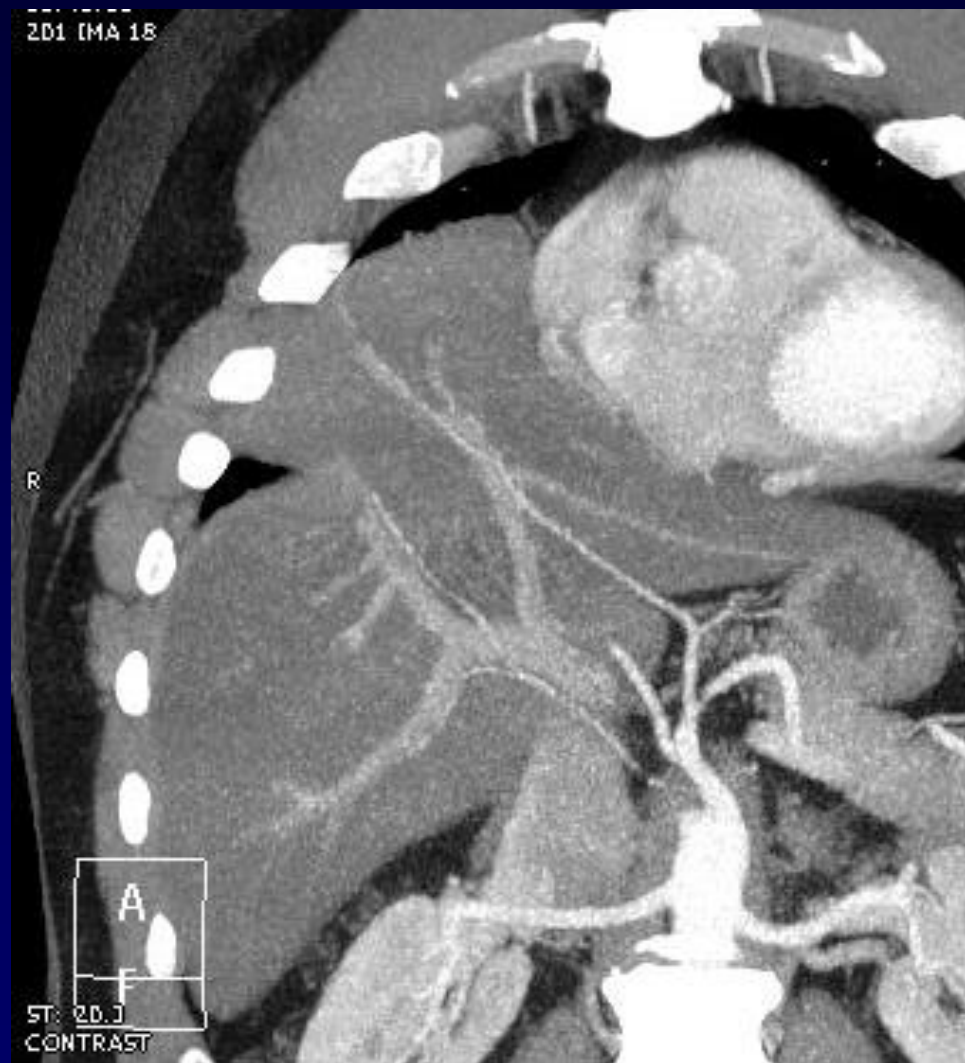

Diagnostic ?



Hernie diaphragmatique Droite contenant une partie du S IV